Fig. 1



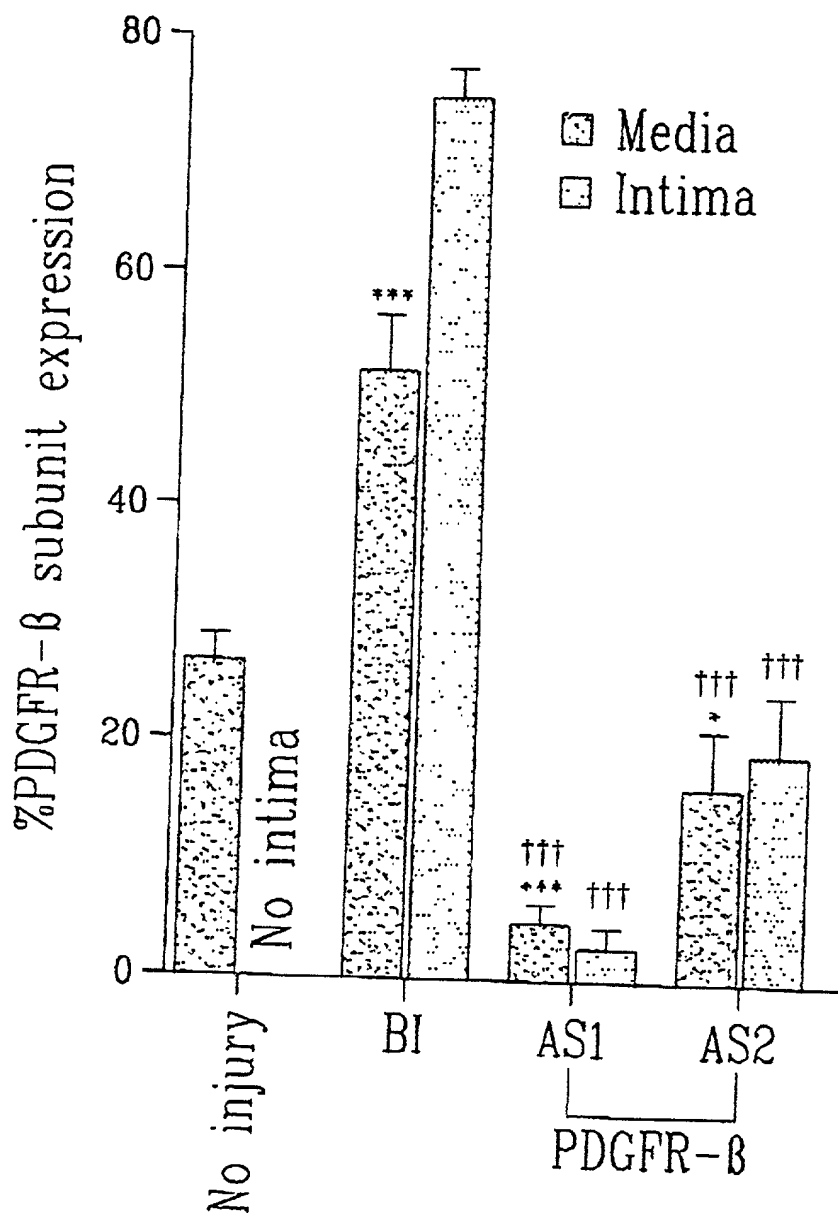

A



B



C



D



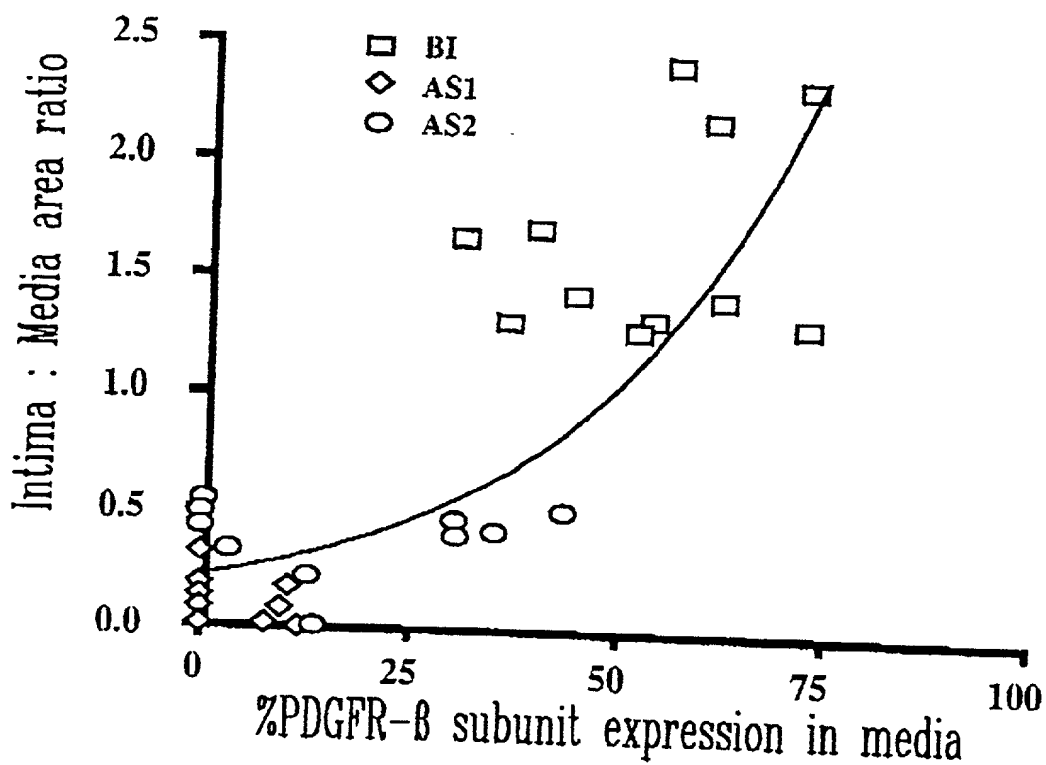

FIGURE 4A

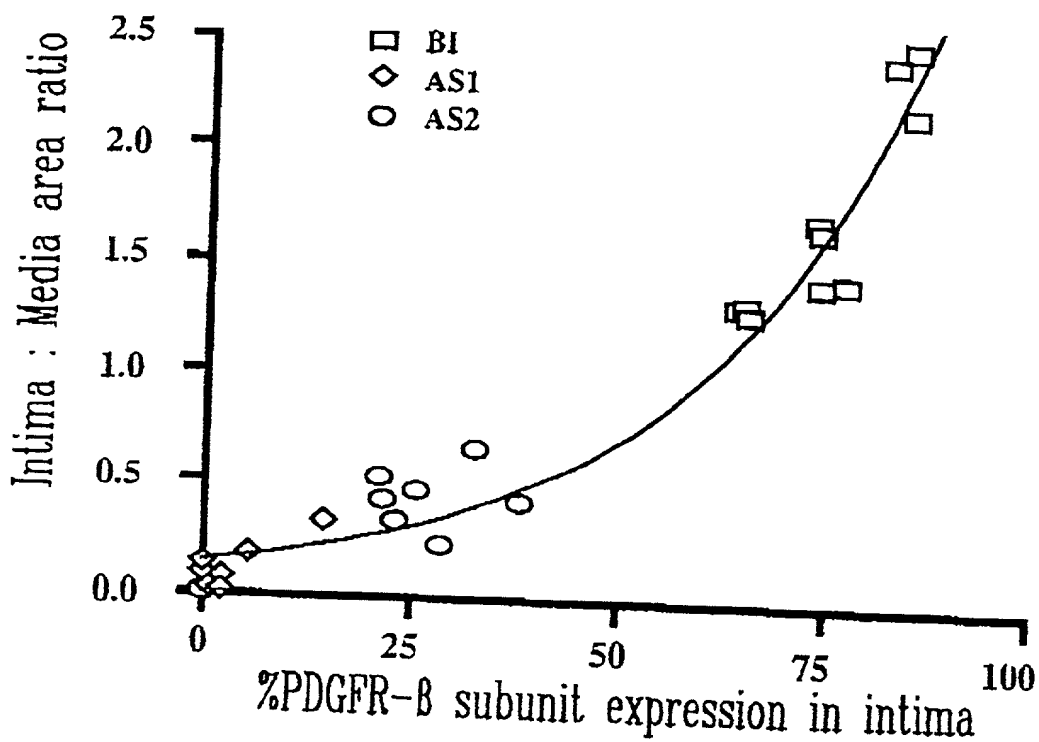

FIGURE 4B



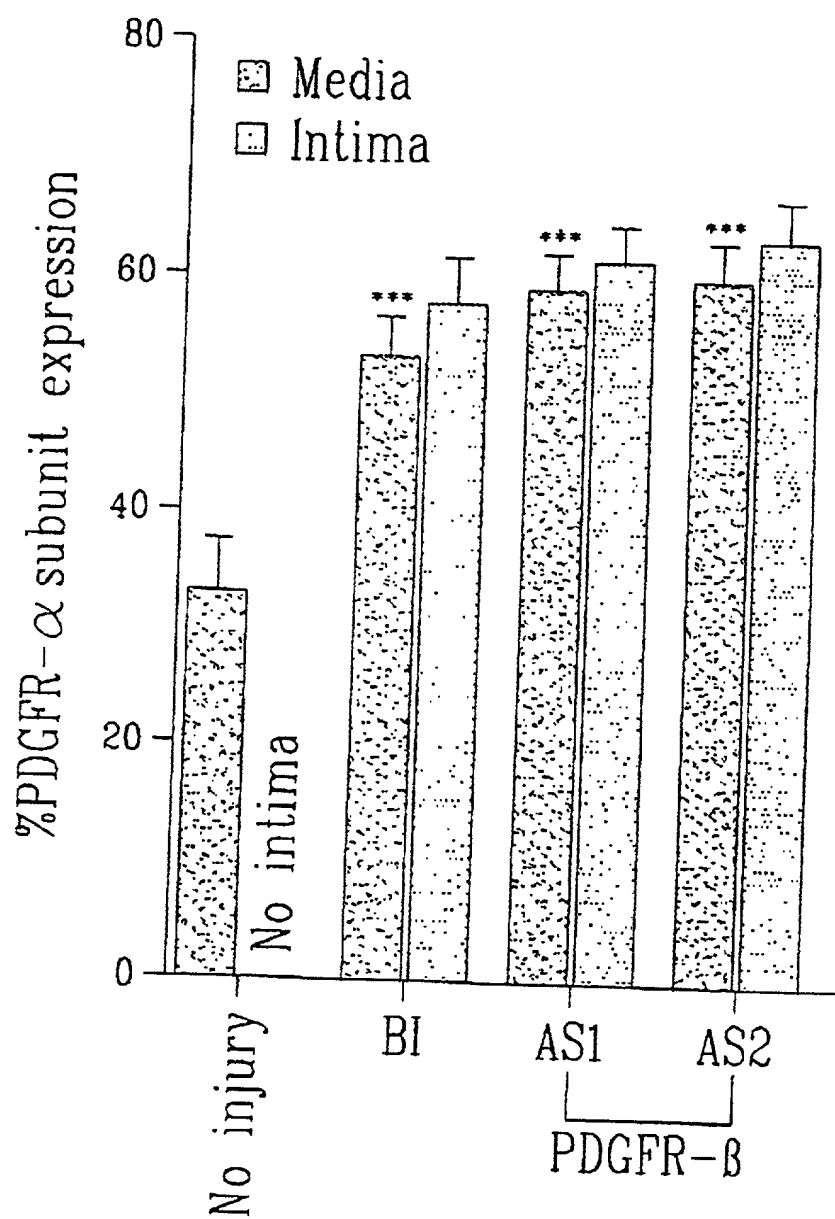

A

B



FEET - 6A

FEET - 6B

C

D



FEET - 6C



FEET - 6D

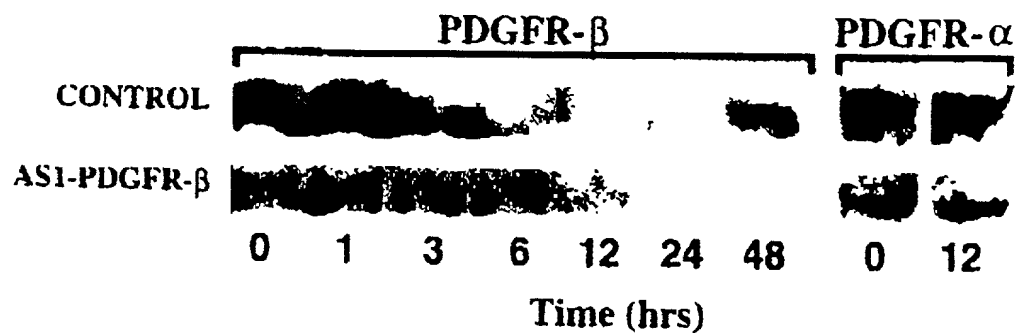

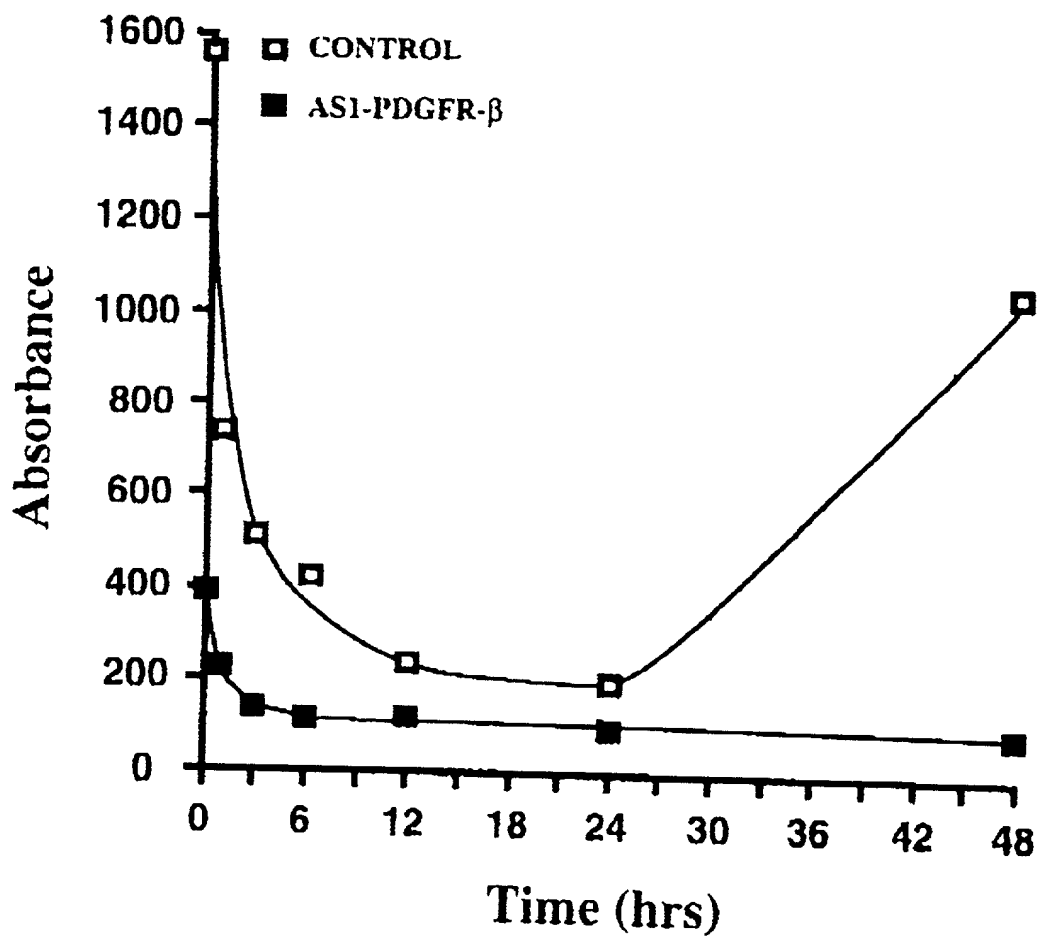

Fig. 7

FIGURE 8



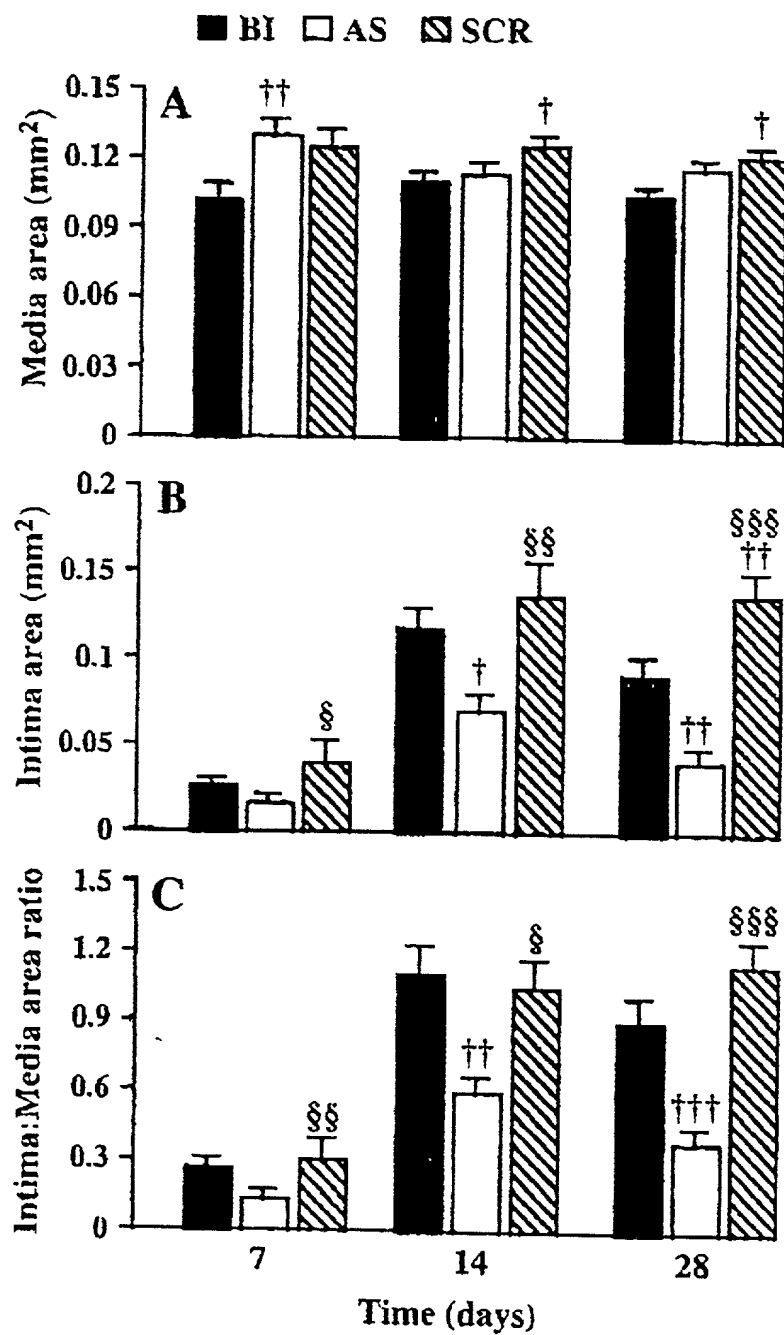

FIGURE 9

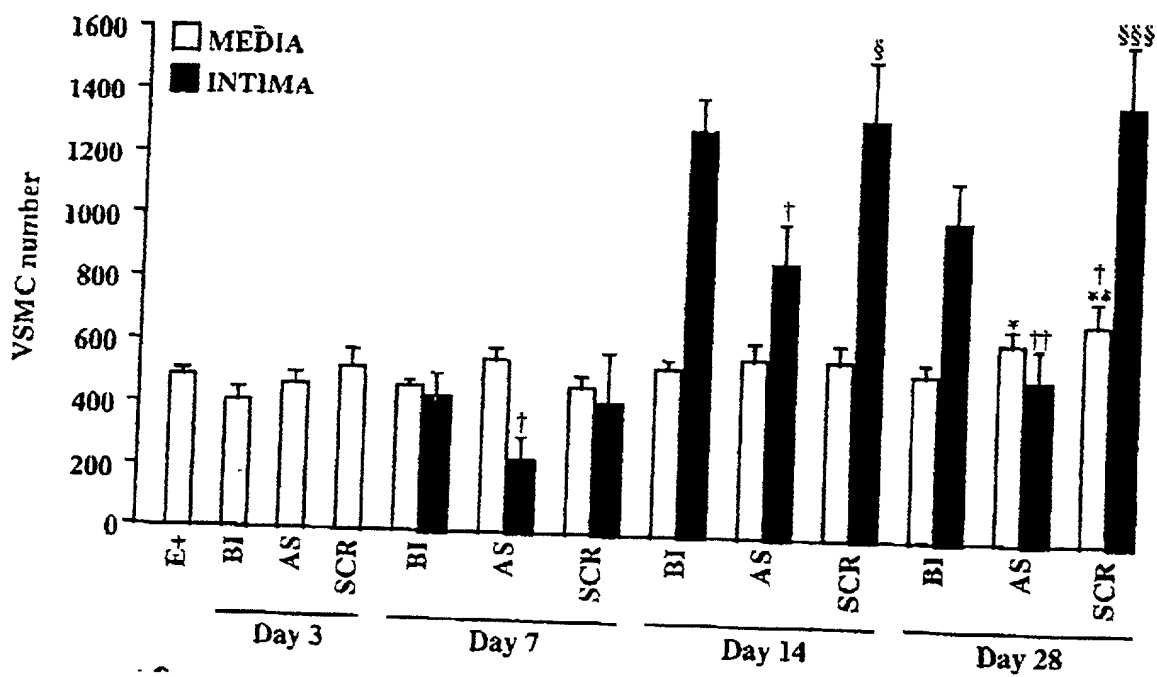

FIGURE 10

Figure 1 consists of four panels (a, b, c, d) showing histological sections of the rat stomach mucosa. Panel (a) shows the mucosal surface with a 100 μm scale bar. Panel (b) shows the mucosal surface with an arrow pointing to the lamina propria. Panel (c) shows the mucosal surface with an arrow pointing to the lamina propria and a label 'PCNA'. Panel (d) shows the mucosal surface with an arrow pointing to the lamina propria and a label 'PCNA'.

FIGURE 11

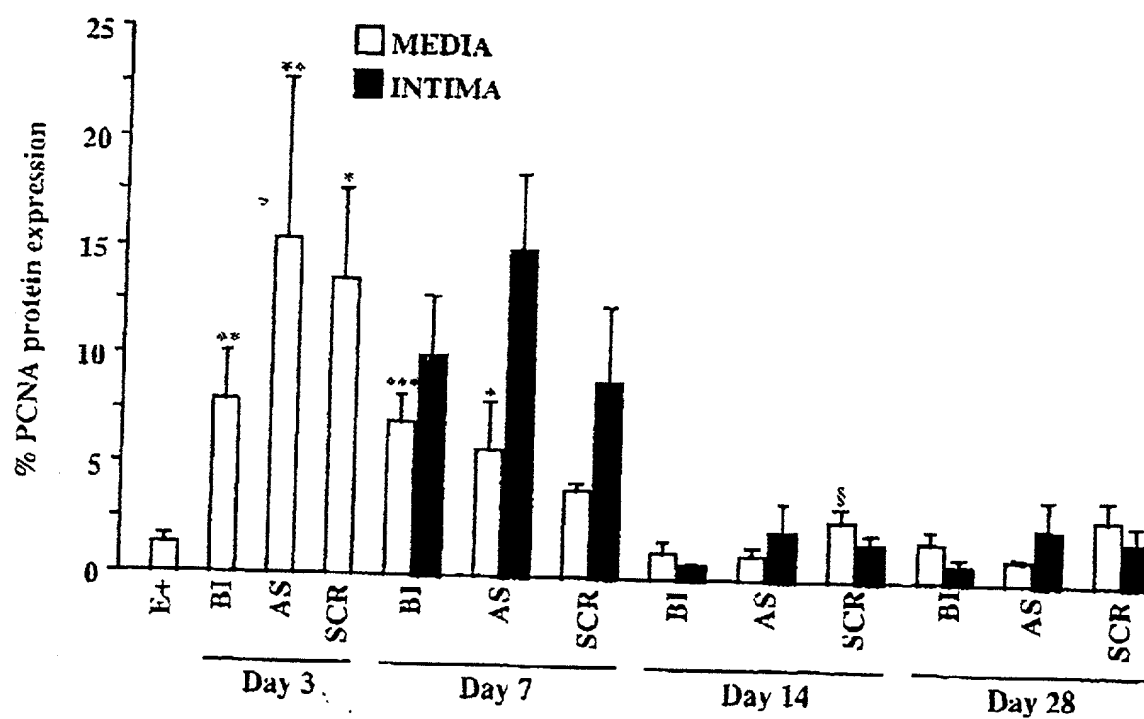

FIGURE 12

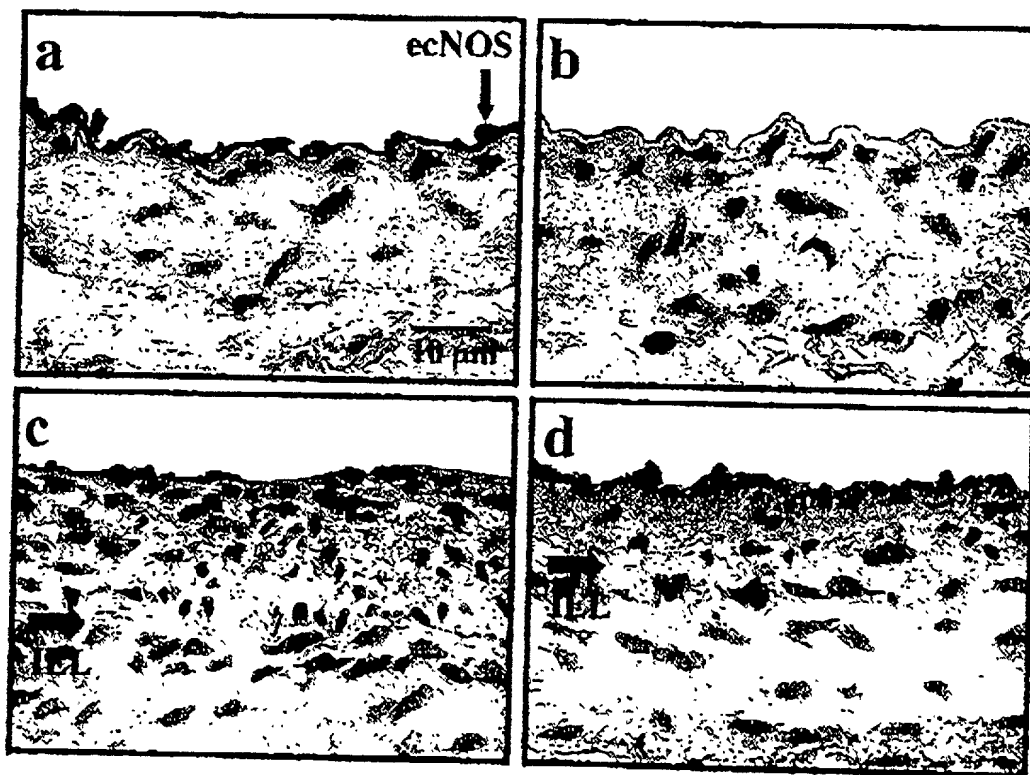

FIGURE 13

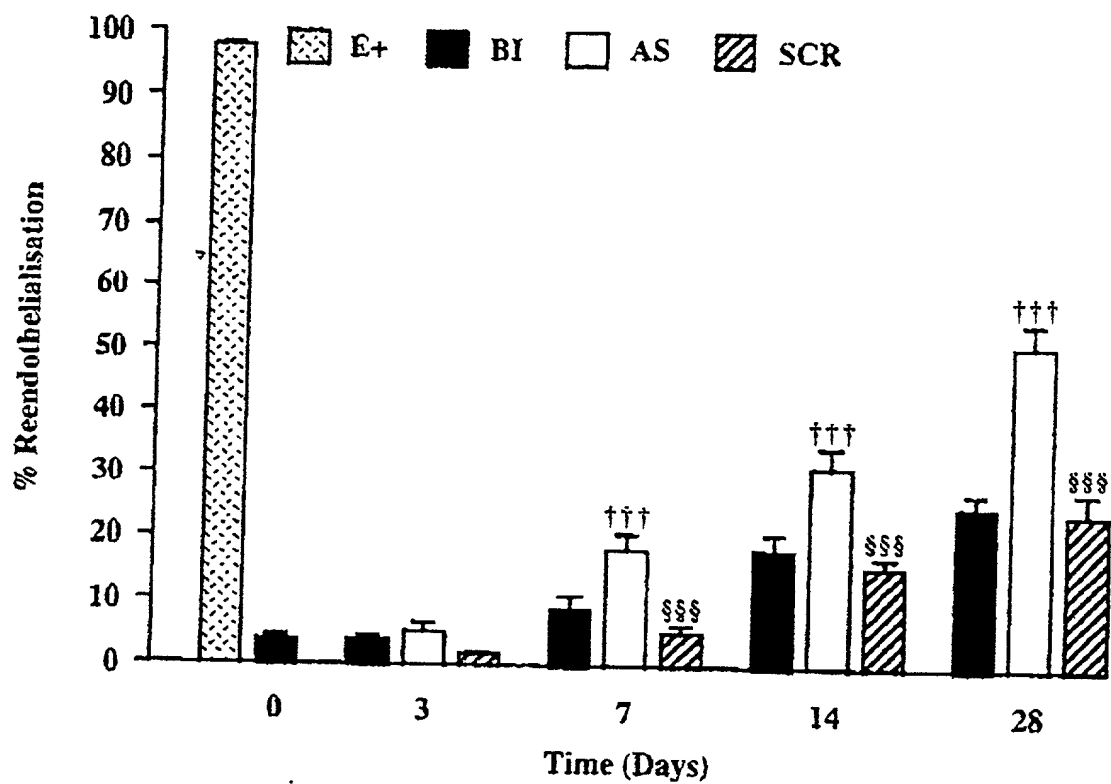

FIGURE 14

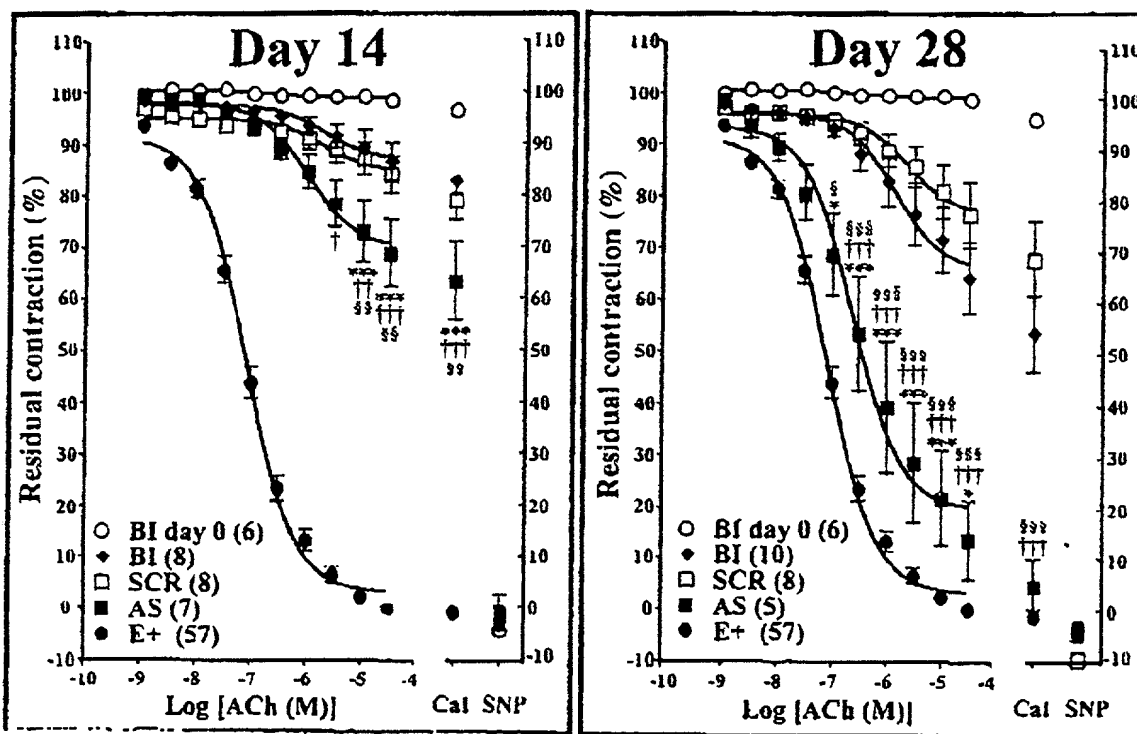

FIGURE 15